

## EDITORIAL

# Is Takotsubo Syndrome a benign condition?



CrossMark

Takotsubo syndrome has emerged as a unique form of acute myocardial injury associated with chest pain or dyspnea, new ST-T segment abnormalities, serum cardiac enzyme release, distinctive transient regional myocardial dysfunction, and absence of significant coronary disease at coronary angiography.<sup>1</sup> Initially described in 1991 by Sato et al in Japan, Takotsubo syndrome became internationally recognized, with more than 1000 reports by 2011.<sup>2</sup> Although its clinical manifestation usually spontaneously resolves over time, Takotsubo syndrome is not always a disease with a benign course.<sup>3</sup>

When evaluating the pathogenesis of Takotsubo syndrome, it seems that further clinical research is required to gain insight into the causes, triggers, and molecular mechanisms that may be involved. The first description of Takotsubo cardiomyopathy was presented as myocardial stunning due to transient simultaneous multivessel coronary vessel spasm.<sup>2</sup> The frequent association of this syndrome with severe emotional or physical stress supports a neurogenic origin of the disease through increased adrenergic stimulation that directly or indirectly affects cardiac perfusion and function. With the use of invasive and noninvasive imaging techniques, several investigators have presented data indicating a role of microvascular dysfunction in Takotsubo syndrome.<sup>4</sup> Indeed, increased coronary microvascular constriction has been indirectly suggested by the presence of reduced TIMI frame count at urgent coronary angiography with improvement of coronary flow reserve at 1 month.

The initial differential diagnosis of Takotsubo syndrome from acute coronary syndrome (ACS) remains challenging (Table 1). The prevalence of Takotsubo syndrome among patients presenting with ACS is reported to range between 1.2% and 2.0%. Although previous studies have indicated that the disease occurs exclusively in postmenopausal women, being often associated with emotional or physical stress, the absence of these features does not preclude the diagnosis of the disorder. Moreover, electrocardiographic changes and cardiac enzymes or BNP elevation on admission

Peer review under responsibility of Hellenic Society of Cardiology.

may not always be sufficient to differentiate between these two disorders.<sup>5</sup> Most importantly, the presence of coronary artery disease is not an exclusion criterion for the diagnosis of the disorder. It seems that definitive diagnosis of the syndrome is only substantiated by the normalization of myocardial dysfunction at follow-up. Cardiac magnetic resonance may also be considered in the differential diagnosis not only in the acute phase but also during the followup, mostly in patients who do not show wall motion abnormality recovery (Figure 1).<sup>6</sup>

Although Takotsubo syndrome has been considered a benign condition, it seems to carry a small but important risk for adverse outcomes.<sup>7</sup> Hemodynamic instability and cardiogenic shock requiring intervention with vasopressor drugs or intra-aortic balloon pump occurs in 15%, and inhospital mortality in 3-5%.<sup>8</sup> Despite complete and often rapid cardiac recovery, posthospital survival may be less than that in the general population of the same age and is similar to patients hospitalized for acute myocardial infarction, largely because of concomitant illnesses.<sup>9</sup> A recurrence rate of 5-10% has also been reported.

The study by Glaveckaité et al. published in this issue of Hellenic Journal of Cardiology represents a comprehensive retrospective analysis of patients diagnosed with Takotsubo syndrome.<sup>10</sup> The authors add important information to previous evidence on the presenting patterns, clinical course, and mid-term outcome of this syndrome. In line with previous studies, this study showed an uneven gender distribution of the disease, with most of the patients indeed being postmenopausal women. Interestingly, however, approximately half of the patients showed no physical or emotional triggers. Most of the patients presented with chest pain (64%) and new electrocardiographic changes (80%); 5% of the patients had non-significant coronary artery disease, whereas the remainder had normal coronary arteries. Most importantly and in line with recent studies, this study illustrates the previously underestimated risk of complications during the acute phase of the disease and highlights the need for concise clinical evaluation, monitoring, and management.<sup>9</sup> The in-hospital mortality in this study was 8%, and the rate of cardiogenic shock was 23%. Interestingly, the only significant predictor of in-hospital

#### http://dx.doi.org/10.1016/j.hjc.2017.03.009

<sup>1109-9666/© 2017</sup> Hellenic Society of Cardiology. Publishing services by Elsevier B.V. This is an open access article under the CC BY-NC-ND license (http://creativecommons.org/licenses/by-nc-nd/4.0/).

Clinical Syndrome	Takotsubo Syndrome	Acute Coronary Syndrome (STEMI/Non-STEMI)
Clinical features		
Clinical Presentation	Acute chest pain/dyspnea in primary Takotsubo	Acute chest/dyspnea (75%)
	Abnormal ECG, troponin elevation,	Other clinical features depending on infarct
	hypotension, arrhythmia, heart failure in	size and comorbidities
	secondary Takotsubo (due to major illness)	
Female gender	~ 90%	~25%
Age	~65 years	~55 years
Prior stress	Physical stress (30–40%), Emotional stress	Uncommon
	(30-40%)	
Absent prior stress	10-20%	Frequent
ECG Characteristics		
ST-segment elevation on	40%-50%, often indistinguishable from anterior	Depending on the culprit coronary artery
initial ECG	ST elevation myocardial infarction	
Blood tests		
Troponin release	90%, peak usually<1 ng/m	100%, peak usually>1 ng/ml
BNP	Varies depending on left ventricular function	Varies depending on left ventricular function
	Usually high	
Echocardiographic Character	istics	
LV function	Severe left ventricular systolic and diastolic	Varies depending on infarct area
	dysfunction with improvement at short term	
LV wall motion abnormalities	Independent of epicardial coronary artery	Involves myocardial segments supplied by the
	distribution:	culprit coronary artery
	- Apical ballooning 75-80%	
	<ul> <li>Midventricular ballooning 10–20%</li> </ul>	
	- Inverted Takotsubo Syndrome ${<}5\%$	
Speckle-tracking	Circumferential impairment of left ventricular	Impaired strain in the myocardial segments
	longitudinal and radial strain	supplied by the culprit coronary artery
Coronary blood flow	Preserved distal to the coronary artery	Reduced or absent distally to the culprit
	Impaired coronary flow reserve in the acute	coronary artery
	phase	
Additional findings	Involvement of right ventricle (10-20%)	Involvement of right ventricle if right corona
	Reversible mitral regurgitation	artery is the culprit vessel
	Left ventricular outflow tract obstruction	Cardiac rupture
	(10–20%)	Mitral regurgitation
	Apical thrombi	Apical thrombi
		Interventricular septum rupture
		Pericardial effusion
Cardiac Magnetic Resonance		
CMR imaging late	Usually absent acutely	Present
gadolinium enhancement	If present acutely, patchy LGE with a focal	
(LGE)	noncoronary artery distribution, which usually	
	resolves at follow-up	

 Table 1
 Differential diagnosis of Takotsubo and acute coronary syndrome.

mortality was peak troponin I levels, although it is known that there is no correlation between troponin levels and the extent of myocardial damage in Takotsubo syndrome. The overall survival was 83%, representing a mortality rate of 17.2% at a mean of 3 years follow-up. Significant predictors of overall survival were BNP elevation and cardiogenic shock on admission. This study, as acknowledged by the authors, is limited by its retrospective nature. Future prospective studies may validate the findings of Glaveckaité et al., who reported herewith and shed additional light on the prognostication and outcome of Takotsubo syndrome. Treatment approaches for this disorder may also need customization based on these factors, with a subset of patients clearly needing more intensive monitoring and management.

## Acknowledgements

Dr Maria Drakopoulou is the recipient of a training grant from the Hellenic Heart Foundation.

## References

- 1. Lyon AR, Bossone E, Schneider B, et al. Current state of knowledge on Takotsubo syndrome: a position statement from the Taskforce on Takotsubo Syndrome of the Heart Failure Association of the European Society of Cardiology. *Eur J Heart Fail*. 2016;18:8–27.
- 2. Sato H, Taiteishi H, Uchida T. Takotsubo-type cardiomyopathy due to multivessel spasm. In: Kodama K, Haze K, Hon M, eds.

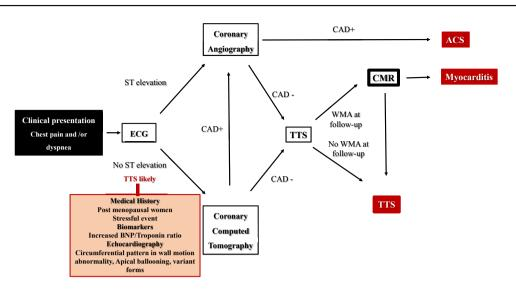

**Figure 1** Diagnostic algorithm of Takotsubo syndrome. ACS: Acute coronary syndrome, CAD: Coronary Artery Disease, ECG: Electrocardiogram, TTS: Takotsubo Syndrome, WMA: Wall Motion Abnormality.

Clinical Aspect of Myocardial Injury: From Ischemia to Heart Failure. Tokyo: Kagakuhyouronsha; 1990:56–64.

- 3. Tanabe Y, Akashi YJ. Improving the understanding of Takotsubo syndrome: consequences of diagnosis and treatment. *Expert Rev Cardiovasc Ther.* 2016;14:737–748.
- Vitale C, Rosano GM, Kaski JC. Role of coronary microvascular dysfunction in Takotsubo cardiomyopathy. *Circ J: Official J Jpn Circ Soc.* 2016;80:299–305.
- Templin C, Napp LC, Ghadri JR. Takotsubo Syndrome: underdiagnosed, underestimated, but understood? J Am Coll Cardiol. 2016;67:1937–1940.
- Citro R, Pontone G, Pace L, et al. Contemporary Imaging in Takotsubo Syndrome. *Heart failure clinics*. 2016;12: 559–575.
- Templin C, Ghadri JR, Diekmann J, et al. Clinical features and outcomes of Takotsubo (stress) cardiomyopathy. N Engl J Med. 2015;373:929–938.
- 8. Stiermaier T, Eitel C, Desch S, et al. Incidence, determinants and prognostic relevance of cardiogenic shock in patients with Takotsubo cardiomyopathy. *Eur Heart J Acute Cardiovasc Care*. 2016;5:489–496.
- **9.** Stiermaier T, Thiele H, Eitel I. Prognosis in patients with Takotsubo cardiomyopathy. *JACC Heart Fail*. 2016;4: 519–520.
- Glaveckaitėa S, Šerpytisa P, Pečiūraitėc D, Puronaitėa R, Valevičienėe N. Clinical features and three-year outcomes of Takotsubo (stress) cardiomyopathy: observational data from one centre. *Hellenic J Cardiol*. 2016;57:428–434.

\*Maria I. Drakopoulou Adult Congenital Heart Disease Centre & Centre for Pulmonary Hypertension, Royal Brompton Hospital, London, UK

National Heart & Lung Institute, Imperial College, London, UK

National and Kapodistrian University of Athens, Greece

Michael A. Gatzoulis Adult Congenital Heart Disease Centre & Centre for Pulmonary Hypertension, Royal Brompton Hospital, London, UK

National Heart & Lung Institute, Imperial College, London, UK

\*Corresponding author. Maria Drakopoulou, MD, PhD, Clinical Fellow in Adult Congenital Heart Disease Royal Brompton Hospital, London, UK. Tel.: +44 7989548712. *E-mail addresses*: M.Drakopoulou@rbht.nhs.uk, mdrakop@ yahoo.gr

> 1 December 2016 Available online 8 April 2017